



# Partial-Thickness Grease Burn

*This presentation contains the opinions of and personal techniques practiced by the treating physician. The techniques presented herein are for informational purposes only. The decision of which techniques to use in a particular clinical application lies with the physician based on patient profile, particular circumstances surrounding the procedure, and previous clinical experiences.*

## General Case Overview

Right forearm and hand affected by the burn. Cytal<sup>®</sup> Burn Matrix technology applied following sharp debridement of burn eschar.

# Initial injury following debridement. Cytal Burn Matrix technology applied.



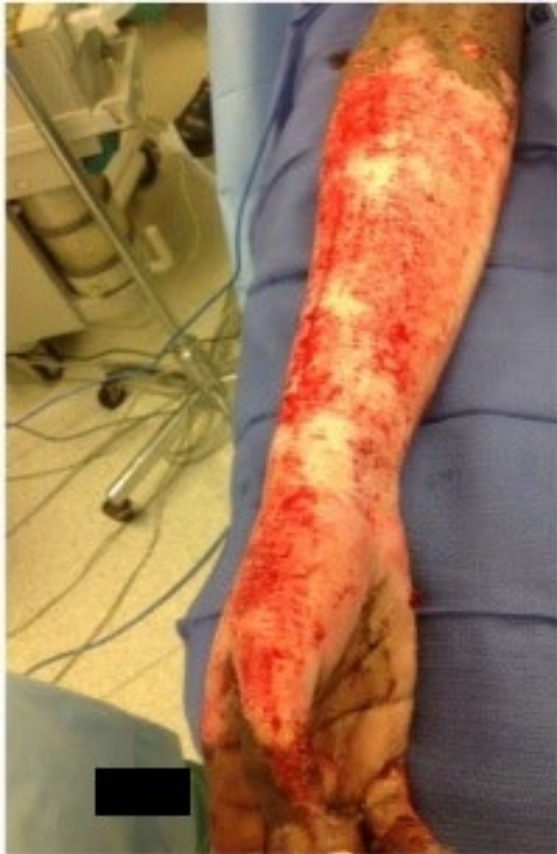

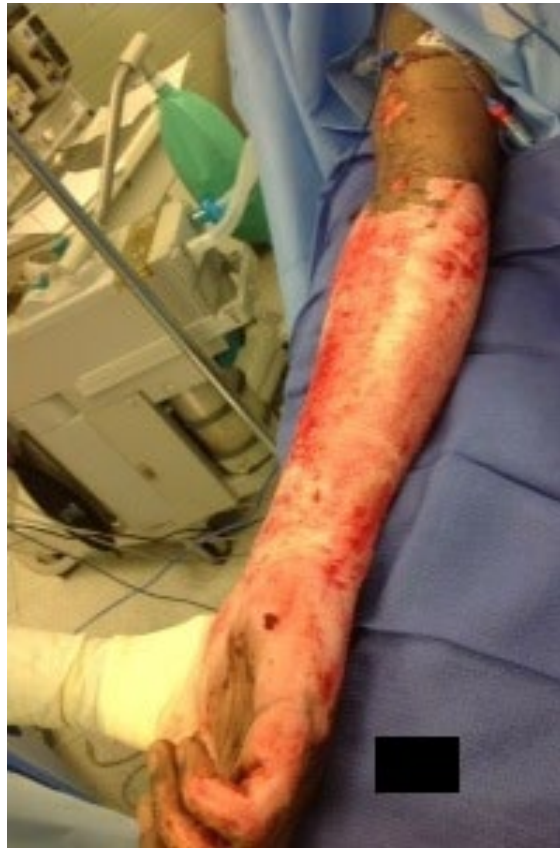

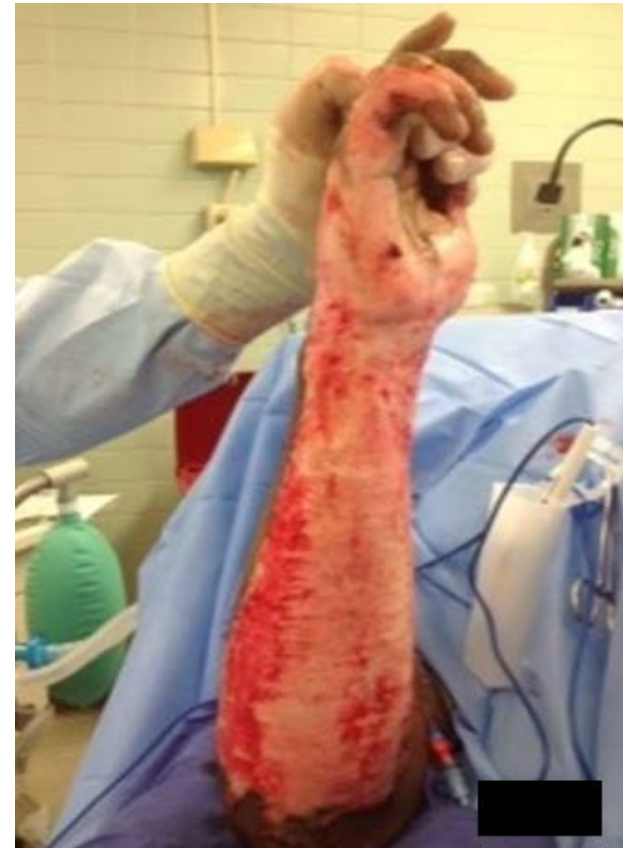

# Six days post-application.



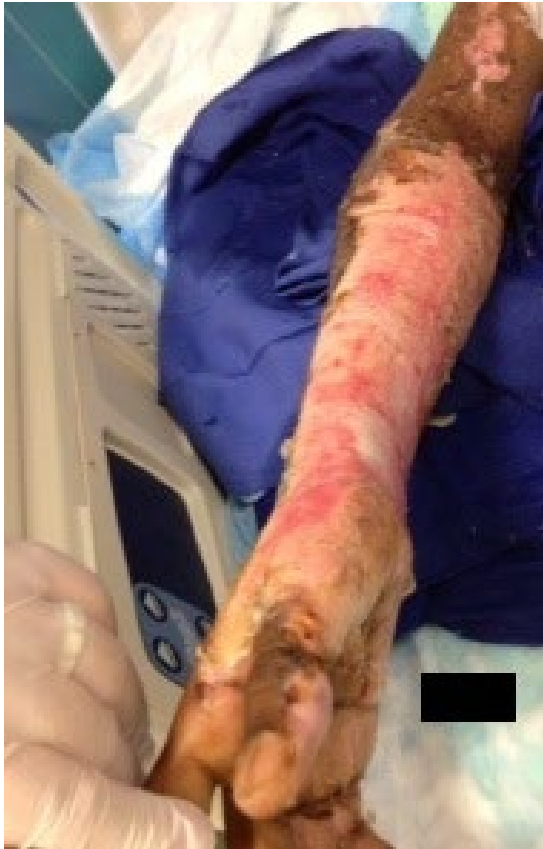

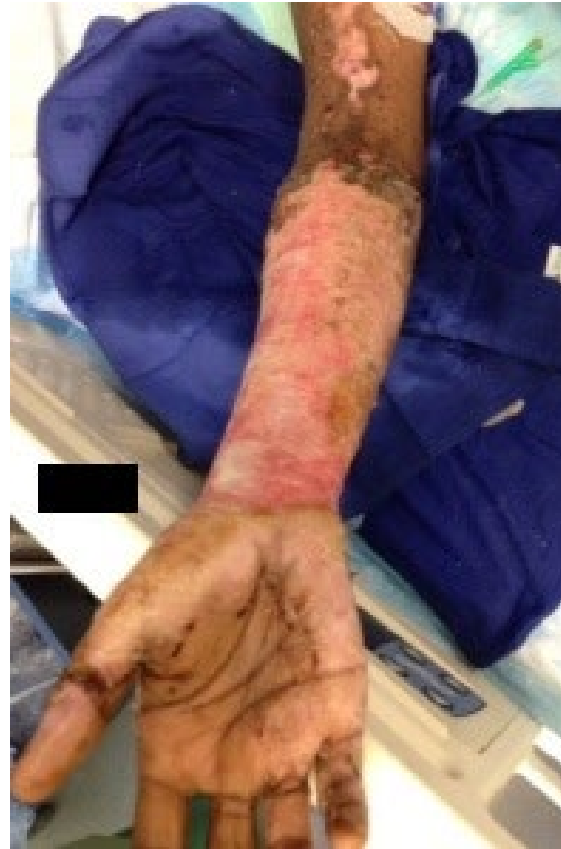

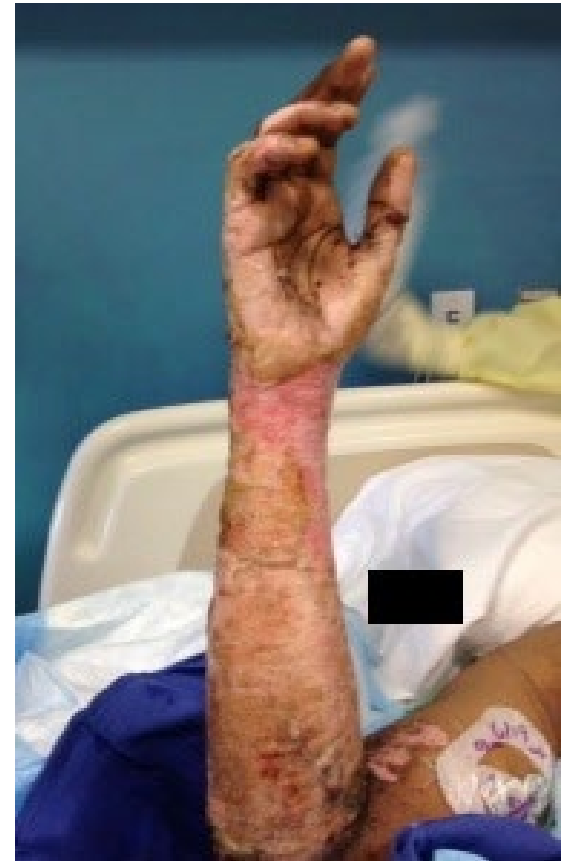

# Twenty days post-application.



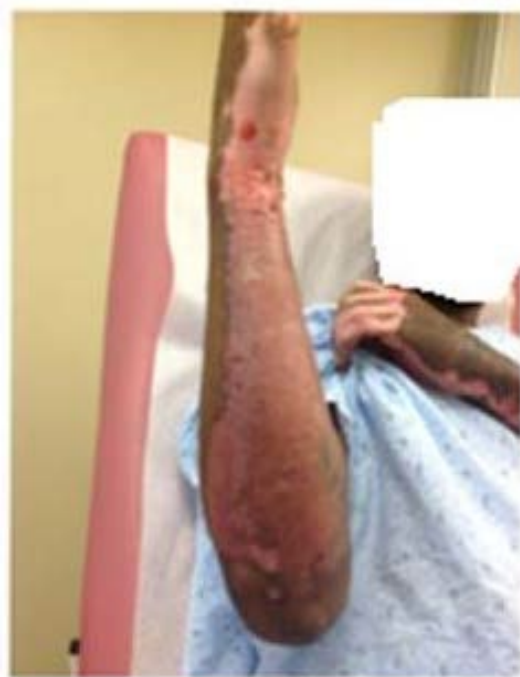

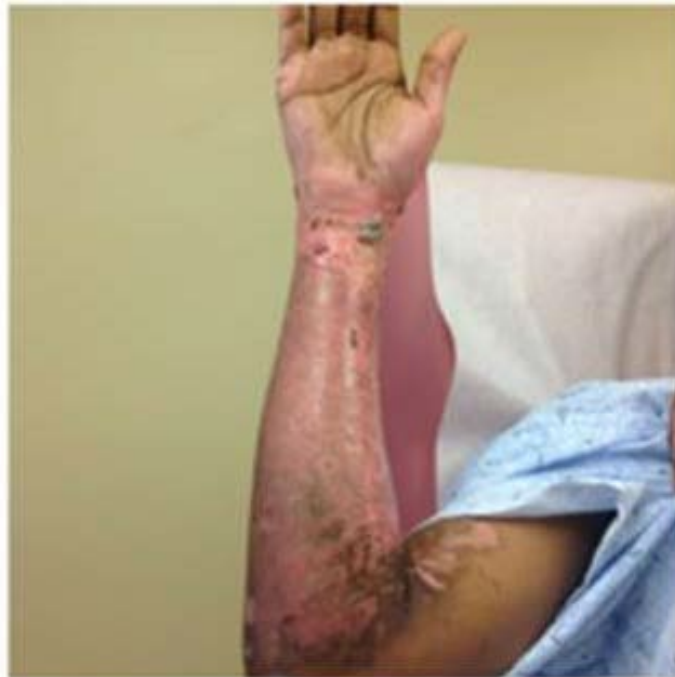

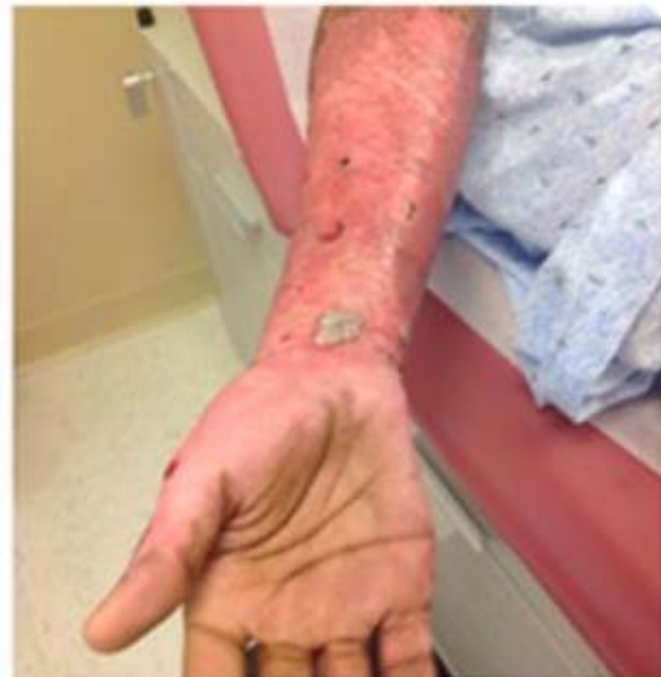

# Thirty-four days post-application.



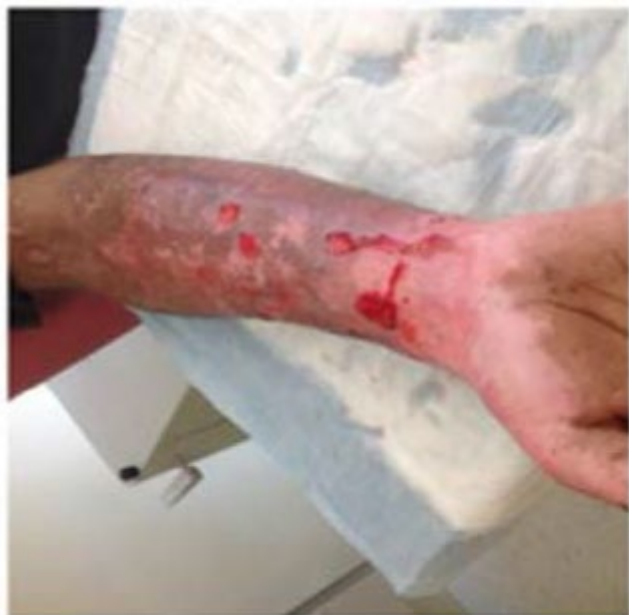

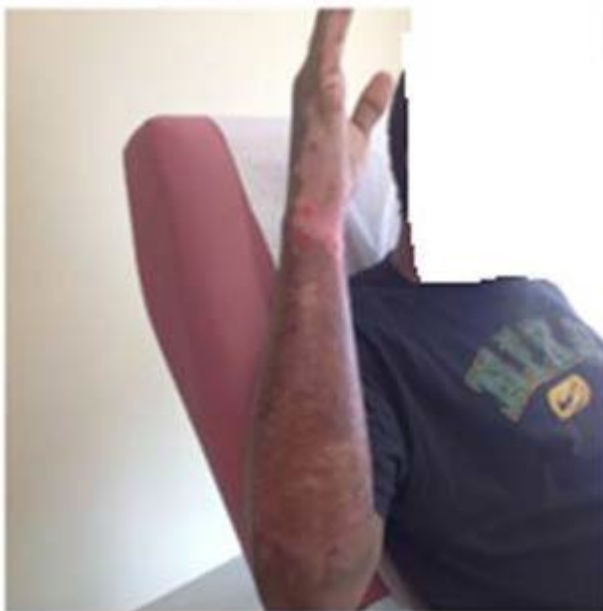

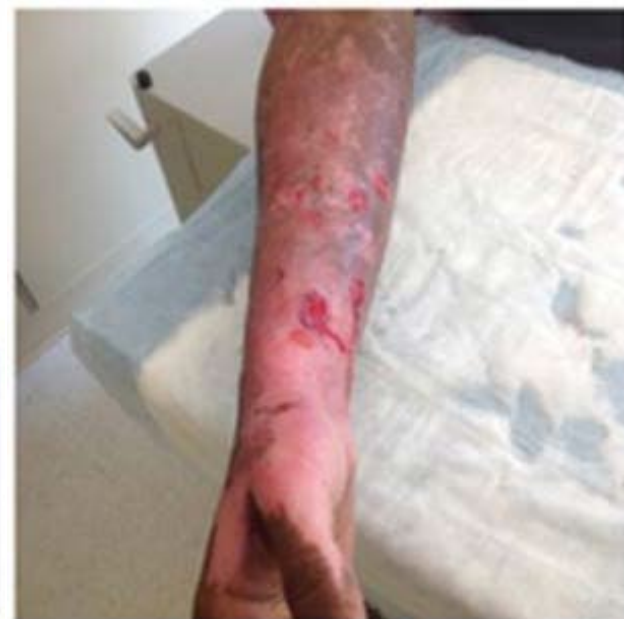

# Before



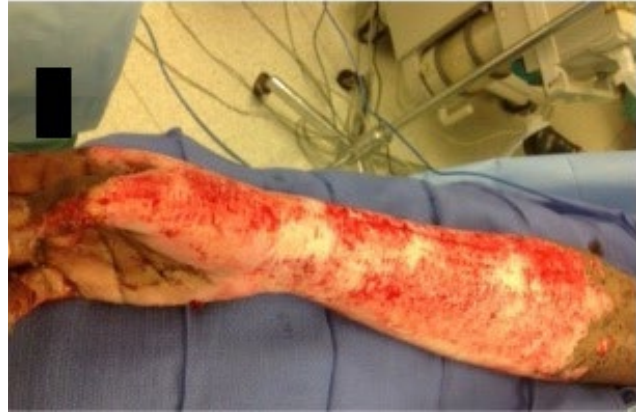

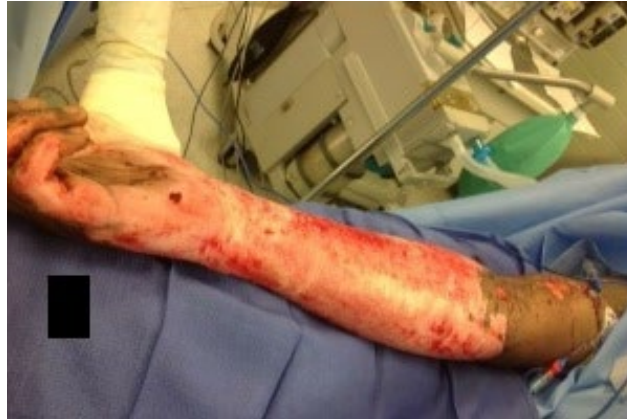

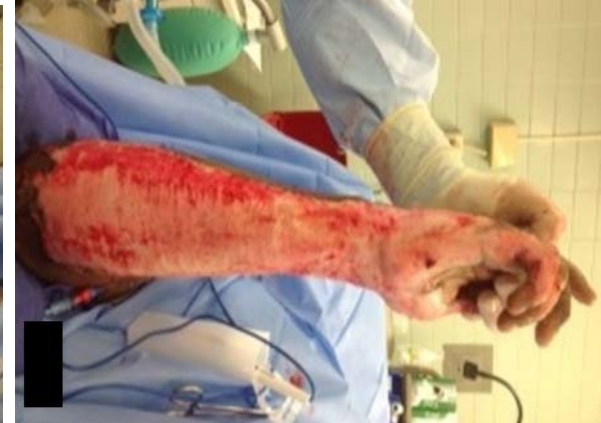

# After

